TURBO CANCER CASE REPORTS: 20 Cancer Cases now documented in the Literature after COVID-19 mRNA Vaccination!

DR. WILLIAM MAKIS MD

MAR 08, 2025 · PAID

71 8 12 Share

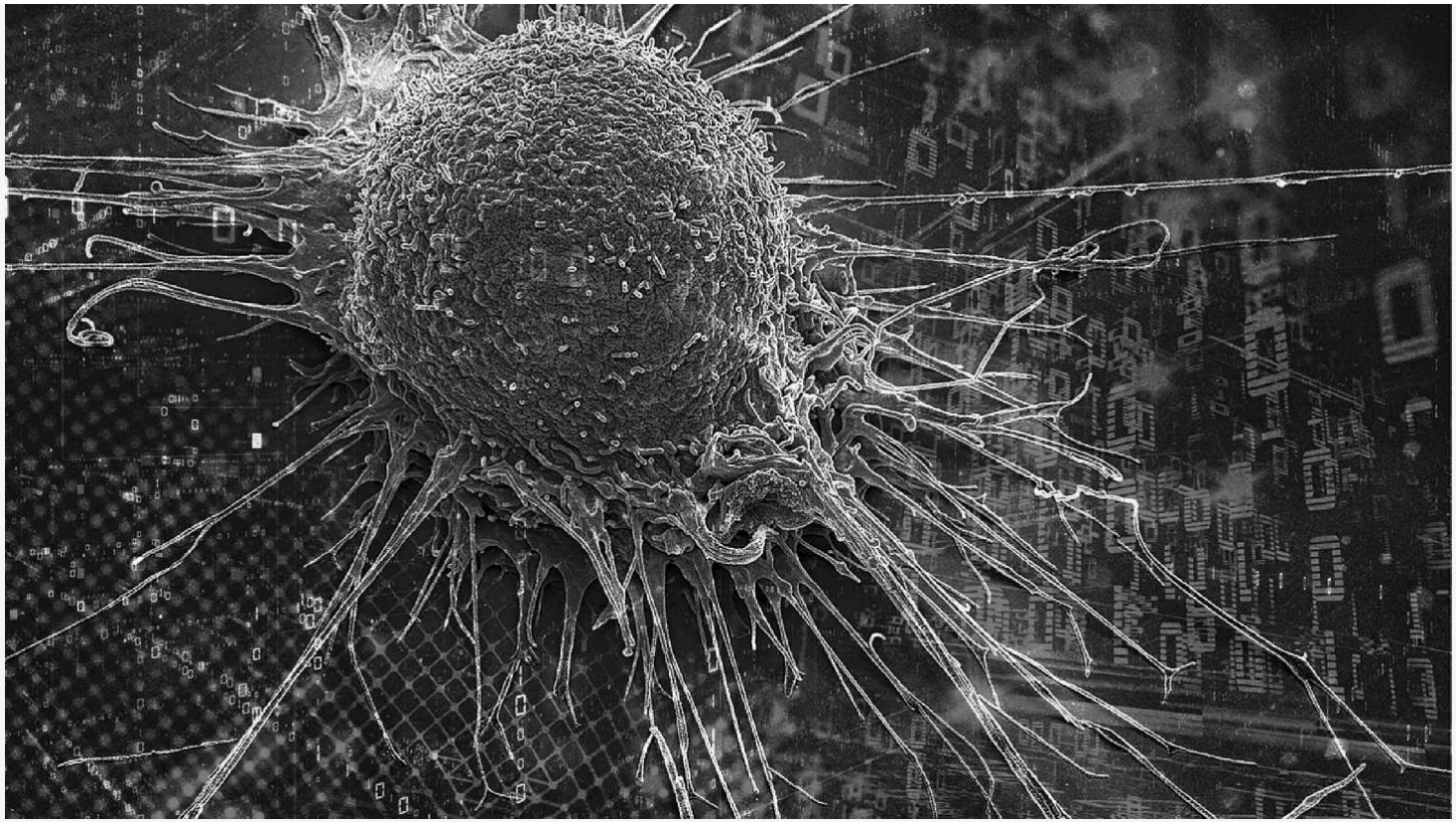

- (2024 Dec, Farhat et al) - **A Case of Rapid Transformation of a Nail Matrix Nevi to Melanoma After Messenger RNA COVID19 Vaccine: A Cause or a Coincidence? (53F, post 3rd mRNA Vaccine)**
- (2024 June, White et al) - **Unilateral conjunctival Classic Kaposi Sarcoma following a COVID 19 booster (75F, post Pfizer booster)**
- (2024 May, Khatri et al) - **Diagnosis of Angioimmunoblastic T Cell Lymphoma After Receiving First Dose of Pfizer/BioNTech (BNT162b2) Vaccine: A Case**

Report (60F, post 1st Pfizer)

- (2024 Apr, Abdurrahman et al) - Primary Cutaneous Adenoid Cystic Carcinoma in a Rare Location With an Immune Response to a BNT162b2 Vaccine (post Pfizer)
- (2024 Apr, Ueda et al) - Fetal hemophagocytic lymphohistiocytosis with intravascular large B-cell lymphoma following coronavirus disease 2019 vaccination in a patient with systemic lupus erythematosus: an intertwined case (61F post 2nd Pfizer)
- (2024 Apr, Gentilini et al) - A Case Report of Acute Lymphoblastic Leukaemia (ALL)/Lymphoblastic Lymphoma (LBL) Following the Second Dose of Comirnaty®: An Analysis of the Potential Pathogenic Mechanism Based on of the Existing Literature (38F post 2nd Pfizer)
- (2024 Mar, Torre-Gomar et al) - Primary Cutaneous CD4 Small/Medium T-Cell Lymphoproliferative Disorder Following COVID-19 Vaccination—What Do We Know about Lymphoproliferative Disorders and Cutaneous Lymphomas after COVID-19 Vaccination? A Report of an Atypical Case and a Review of the Literature (30M post 1st Pfizer)
- (2023 Nov, Stephan et al) - Primary cutaneous marginal zone lymphoproliferative disorder following COVID-19 vaccination (57M post 1st Moderna)

- (2023 Sep, Kyriakopoulos et al) - Bell's palsy or an aggressive infiltrating basaloid carcinoma post-mRNA vaccination for COVID-19? A case report and review of the literature (56M post 1st Pfizer)
- (2023 Apr, Tachita et al) - Newly diagnosed extranodal NK/T-cell lymphoma, nasal type, at the injected left arm after BNT162b2 mRNA COVID-19 vaccination (73M post 1st Pfizer)
- (2023 Apr, Bae et al) - Development of High-Grade Sarcoma After Second Dose of Moderna Vaccine (73F post 2nd Moderna)
- (2023 Jan, Cavanna et al) - Non-Hodgkin Lymphoma Developed Shortly after mRNA COVID-19 Vaccination: Report of a Case and Review of the Literature (66M post 3rd Pfizer)
- (2023 Asif et al) - Unusual Clinical Presentation of Clear Cell Sarcoma in a Young Woman (Young woman post 2nd Moderna)
- (2022 Sep, Revenga-Porcel et al) - Anaplastic large cell lymphoma at the SARS-CoV2 vaccine injection site (76M lymphoma after 3rd Moderna mRNA)
- (2022 Aug, Sekizawa et al) - Rapid progression of marginal zone B-cell lymphoma after COVID-19 vaccination (BNT162b2): A case report (80F lymphoma after 1st Pfizer)
- (2022 Jun, Zamfir et al) - Hematologic Malignancies Diagnosed in the Context of the mRNA COVID-19 Vaccination Campaign: A Report of Two Cases (58F post 2nd Pfizer, 53M post 2nd Pfizer both lymphoma)

- (2022 Apr, Mitsui et al) - **Two cases of axillary lymphadenopathy diagnosed as diffuse large B-cell lymphoma developed shortly after BNT162b2 COVID-19 vaccination (67M post 2nd Pfizer, 80F post 2nd Pfizer both lymphoma)**
- (2021 Nov, Goldman et al) - **Rapid Progression of Angioimmunoblastic T Cell Lymphoma Following BNT162b2 mRNA Vaccine Booster Shot: A Case Report (66M lymphoma post 3rd Pfizer)**

My Take...

I provide these published 20 COVID-19 mRNA Vaccine Induced Turbo Cancer Cases in a scientific reference format style.

These are part of my presentation to National Citizen's Inquiry on March 8th, 2025.

Recommend COVID Intel - by Dr.William Makis to your readers

In depth INTEL on COVID-19, Sudden Deaths, mRNA Vaccines, Turbo Cancer, Cancer Treatments, Ivermectin, Fenbendazole, Vaccine injuries, H5N1, New Pandemics and so much more...